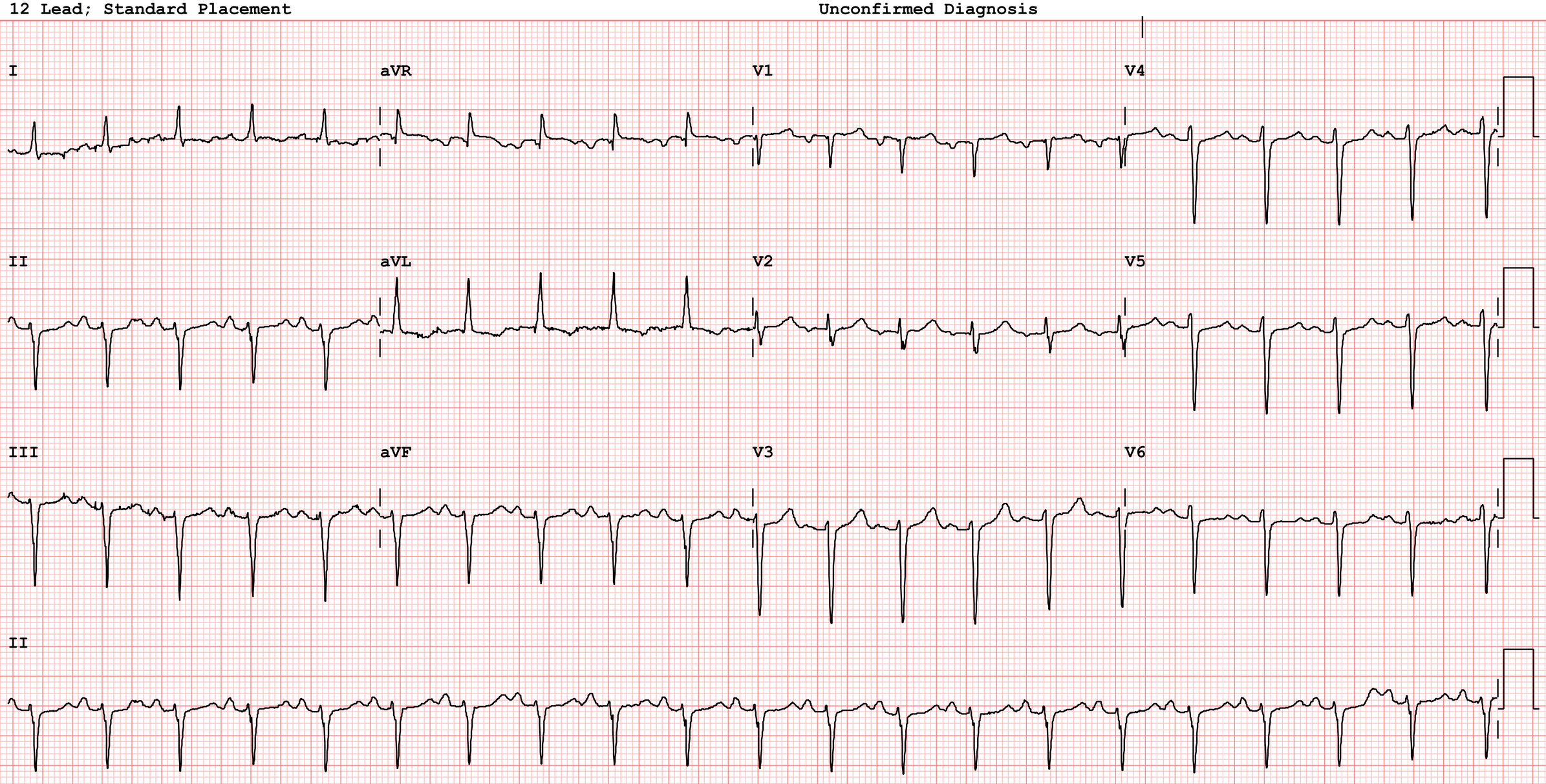
MADIPELLY LAXMINARAYANA 26/02/2021 10:25:50

71 Years Male SRINIVASA HEART CENTRE,HNK,WGL.

Rate	123	. SINUS TACHYCARDIA	rate> 99
RR	488	. ABNORMAL R-WAVE PROGRESSION, LATE TRANSITION	QRS area<0 in V5/V6
PR	153	. INFERIOR INFARCT, OLD	Q >35mS, II III aVF
QRSD	88	. LATERAL LEADS ARE ALSO INVOLVED	lat Q or ST-T abnormalities
QT	317		
QTcB	454		
QTcF	403		
--AXIS--			
P	74		
QRS	-74		
T	111		

- ABNORMAL ECG -

12 Lead; Standard Placement Unconfirmed Diagnosis



Device: Speed: 25 mm/sec Limb: 10 mm/mV Chest: 10.0 mm/mV F 60~ 0.15-150 Hz 100B CL P?